Unveiling the Endoscopic Era: A Comprehensive Guide to Endoscopic Management of Colorectal T1 SM Carcinoma



Endoscopic Management of Colorectal T1(SM)

Carcinoma by Joe Words★ ★ ★ ★ ★ 4 out of 5Language: EnglishFile size: 35182 KBText-to-Speech: EnabledScreen Reader: SupportedEnhanced typesetting : EnabledPrint length: 188 pages

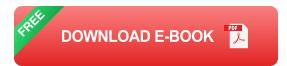

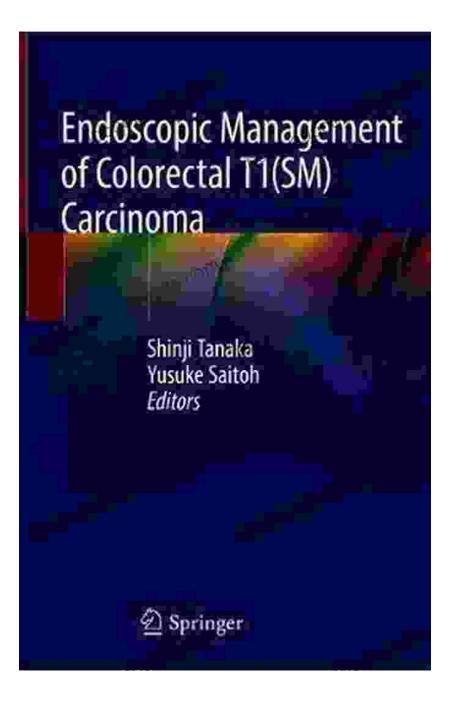

Colorectal cancer remains a leading cause of morbidity and mortality worldwide, with a significant proportion of cases diagnosed as early-stage T1 SM carcinoma.

Traditionally treated with surgical resection, advancements in endoscopic techniques have revolutionized the management of T1 SM carcinoma,

offering minimally invasive alternatives with comparable or even superior outcomes.

This comprehensive guide provides a detailed account of endoscopic management of colorectal T1 SM carcinoma, empowering healthcare professionals with the knowledge and expertise to deliver optimal patient care.

Endoscopic Techniques

Endoscopic management of T1 SM carcinoma involves two primary techniques:

Endoscopic Mucosal Resection (EMR)

EMR involves the endoscopic removal of the tumor and a small margin of surrounding mucosa. It is typically used for small, flat lesions (≤2 cm) without evidence of submucosal invasion.

Endoscopic Submucosal Dissection (ESD)

ESD allows for the en bloc resection of larger lesions (≥ 2 cm) or those with suspected submucosal invasion. It involves a more complex technique, utilizing specialized instruments to carefully dissect the tumor from the underlying submucosa.

Patient Selection

Careful patient selection is crucial for successful endoscopic management of T1 SM carcinoma. Key factors to consider include:

Tumor size and location

- Absence of high-risk features (e.g., invasion, poor differentiation)
- Patient's overall health and comorbidities

Procedure Details

Endoscopic procedures are typically performed under conscious sedation in an outpatient setting. The choice of technique depends on the characteristics of the tumor.

EMR: A snare is used to grasp and excise the tumor and surrounding mucosa.

ESD: Specialized knives are employed to make precise incisions and dissect the tumor from the submucosa.

Post-Procedure Care

After the procedure, patients are monitored for any complications, such as bleeding or perforation. Regular follow-up appointments are scheduled to assess healing and monitor for recurrence.

Outcomes and Benefits

Endoscopic management of T1 SM carcinoma has demonstrated excellent outcomes, including:

- High curative rates (up to 95%)
- Low complication rates
- Minimal scarring and preservation of bowel function
- Reduced risk of recurrence compared to surgical resection

Endoscopic management has emerged as a preferred approach for earlystage colorectal T1 SM carcinoma. With its minimally invasive nature, high success rates, and excellent outcomes, it offers patients a superior alternative to surgical resection.

This comprehensive guide provides a detailed overview of the endoscopic techniques, patient selection, procedure details, post-procedure care, and outcomes associated with endoscopic management of colorectal T1 SM carcinoma.

Healthcare professionals are encouraged to embrace these advancements and incorporate endoscopic techniques into their practice to enhance patient care and improve overall outcomes.



Endoscopic Management of Colorectal T1(SM)

Carcinoma by Joe Words

🚖 🚖 🚖 🚖 4 out of 5	
Language	: English
File size	: 35182 KB
Text-to-Speech	: Enabled
Screen Reader	: Supported
Enhanced typesetting	ng : Enabled
Print length	: 188 pages

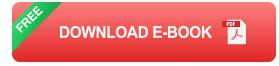



Your Essential Guide to the Best Cities in the US: A Comprehensive Multi-Language City Guide

Are you planning a trip to the United States and want to experience the vibrant culture and diverse cities it has to offer? Look no further than our...



"Born Again Bikers: View from the Pillion" - The Ultimate Motorcycle Memoir for Adrenaline Junkies and Soul Seekers Alike

A Journey of Self-Discovery and the Transformative Power of Embraceing Adventure, Freedom, and a Love of Two Wheels In her captivating...